

Tehran University of Medical Sciences Publication http://tums.ac.ir

Iranian J Parasitol

Open access Journal at http://ijpa.tums.ac.ir



Iranian Society of Parasitology http://isp.tums.ac.ir

Case Report

Human Linguatulosis Caused by *Linguatula serrata* in the City of Kerman, South-eastern Iran-Case Report

Rostam YAZDANI ¹, *Iraj SHARIFI ², Mehdi BAMOROVAT ², Mohammad Ali MOHAMMADI ²

- 1. Physiology Research Center, Kerman University of Medical Sciences, Kerman, Iran
- 2. Leishmaniasis Research Center, Kerman University of Medical Sciences, Kerman, Iran

Received 11 Sep 2013
Accepted 09 Jan 2014

Keywords:

Linguatulosis, Linguatula serrata, Halzoun syndrome, Iran

*Correspondence Email:

iraj.sharifi@yahoo.com

Abstract

Human linguatulosis poses an important medical and veterinary concern in endemic countries. Animals, as reservoir host, play a major role in transmission of infestation and epidemiology of the disease. This study reports a case of human linguatulosis caused by *Linguatula serrata* in the city of Kerman, South-eastern Iran. A woman suffering from upper respiratory symptoms is presented. The patient consumed raw liver of sheep who was admitted to the Afzalipour University Hospital in Kerman for the symptoms of upper respiratory tract. In microscopic examination of the nasopharyngeal discharge, *L. serrata* was detected. This report has future medical implication in precise diagnosis of *L. serrata* in patients with complaints of nasopharyngeal symptoms.

Introduction

inguatula serrata, entitled tongue worm, and a worm-like blood sucking parasite; belongs to the phylum Pentastomida. This zoonotic pentastomid para-

site live mainly in the nasal passages and frontal sinuses of carnivorous, principally of dog and occasionally other animals including reptiles, birds and mammals (1). The eggs,

Available at: http://ijpa.tums.ac.ir

containing embryos are expelled either with nasal secretions or in the feces. When ingested by an intermediate host such as rodents (rabbits and rats), ruminants (sheep, goats, cattle and camels) and accidentally by humans (1), the embryos migrate to the mesenteric lymph nodes and various other organs, where they feed on blood and fluids and molt to become mature nymphal stage. The nymph may retain alive in the intermediate host for at least two to three years, where they become encapsulated (2).

Humans are accidentally infected by ingesting water and vegetables or frequently by eating raw liver containing nymphs (2). To cause infection the nymphs must cling to the mucus membrane of the mouth before being swallowed or when vomited. In human beings they may produce no symptoms, but sometimes cause severe catarrh, bleeding and suppuration and may cause much sneezing, difficulty in breathing, irritations and discomfort of upper respiratory tract, when they obstruct the nasal passages (1, 2).

In Iran, high prevalence of *L. serrata* infestations (range; 16.1% - 76.5%) in dogs, sheep, goats, cattle and camels from Shiraz (3), Shahre-kord (4, 5), Kerman (6-9), Tabriz (10), Rafsanjan (11), Nagaf-Abad (12) and Isfahan (13) have already been reported. Sporadic infestation of human linguatulosis have been documented from different provinces of Iran including Tehran (14, 15), Mashhad (16) and Shiraz (17).

This study was aimed to report an interesting case of human linguatulosis in the city of Kerman in 2013. This study has future medical implication in precise diagnosis of *L. serrata*, when nasopharyngeal symptoms are suspected.

Case presentation

A 32-year-old woman was admitted to the respiratory tract clinic at the Afzalipour Hospital of Kerman University of Medical Scienc-

es in the city of Kerman, the center of Kerman province, south- eastern Iran in 2013. She used to consume raw liver of sheep for many years, a traditional belief for its nutritional values. The last time she ate pieces of raw liver, she felt burning sensation and itching irritation of the upper respiratory mucus membranes in particularly nasopharyngeal region and throat.

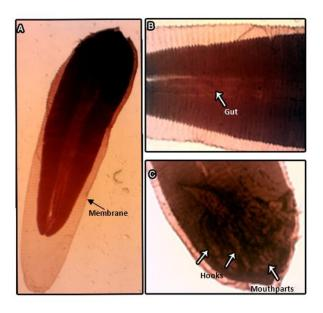

Fig. 1: Liguatula serrata demonstrating(A) a nymphal instar(B) gut in mid-posterior and (C) two pairs of hooks around the mouthparts

The condition became worst, gradually within a week, where other symptoms including sneezing, coughing and respiratory discharges appeared, progressively. Upon examination by nasopharyngoscopy and bronchoscopy, no foreign bodies were observed. Following further coughing, accompanied by blowing of the nasal areas, three worm-like pentastomid were expelled. They were transferred to the Department of Parasitology and Mycology at the School of Medicine in Kerman University of Medical Sciences for further differentiation.

The pentostomids were fixed in ethanol and stained by acetic carmine and mounted. They were examined under a conventional light microscope and identified as the nymphal instars of *Linguatula serrata*. In close microscopic examination, the head actually consists of the mouth, two pairs of hooks, and surface membrane with spines and marginal segmentation (Fig. 1).

The parasite was 4.2 mm in length, appeared whitish with a typical tongue- like, flattened shape, superficially segmented and rounded anteriorly while pointed at the posterior end. Cetirizine medicine and Flixonase aqueous nasal spray were used for treatment of allergic reaction induced by *L. serrata*. The patient was also administered physiological saline solution for washing the nasal areas. Follow- up examination of the patient showed no symptoms or complaints, with a thankful appreciation and comfortable feeling.

Discussion

Linguatulosis due to *L. serrata* is a cosmopolitan pentastomid, mainly in carnivorous and herbivorous animals (3-13). Human infestations have sporadically been reported from Latin Americas, Africa, Asia and Europe (2). Most of the infestation is acquired by ingesting vegetables or water contaminated with pentostome eggs or by consuming undercooked and raw liver of livestock (1).

The symptomatic condition of the patient in this report is much like that of marrara or halzoun syndrome caused by L. serrata (18), an inflammation and itching of the upper respiratory tract. Similar sporadic linguatulosis of human has previously been reported from different provinces of Iran (14-17) and other countries (18, 19). Interestingly, high prevalence of infestations in dogs and ruminants (sheep, goats, cattle and camels), as definitive and intermediate hosts, respectively, play an important role in epidemiology of human linguatulosis, in this county. These animals as potential source of infection and as a threat, pose an important public health and veterinary concern worldwide, mainly in endemic counties such as Iran.

Physicians should be aware and consider *L. serrata* infestation in patients with complaints of upper respiratory tract symptoms, especially in endemic areas, where humans consume raw or under-cooked liver or when they are in close contact with domestic and home- reared animals.

Acknowledgements

The authors declare that there is no conflict of interests.

References

- Schmidt GD, Robert LS, Janory J. Foundations of parasitology. 9th ed. Mc Graw-Hill, New York; 2013. pp. 564-565.
- 2. David TJ, William AP, Petri J. Markell and Voge's medical parasitology. 9th ed. Saunders Elsevier; 2006. St. Louis Missouri, pp; 336-337.
- 3. Oryan A, Sadjjadi SM, Mehrabani D, Rezaei M. The status of *Linguatula serrata* infection of stray dogs in Shiraz, Iran. Comp Clin Pathol. 2008; 17: 55-60.
- Meshgi B, Asgarian O. Prevalence of *Linguatula* serrata infection in stray dogs of Shahrekord, Iran. J Vet Med Ser B. 2003; 50: 466–467.
- Shekarforoush SS, Arzani P. The study of prevalence rate of *L. serrata* nymphs in liver of sheep, goats and cattle in Shahre-kord, Iran. Iranian J Vet Res. 2001; 2: 57-62.
- Nourollahi Fard SR, Kheirandish R, Norouzi Asl E, Fathi S. Mesenteric and mediastinal lymph node infection with *Linguatula serrata* nymphs in sheep slaughtered in Kerman slaughterhouse, southeast Iran. Trop Anim Health Prod. 2011; 43: 1-3.
- 7. Nourollahi Fard SR, Kheirandish R, Norouzi Asl E, Fathi S. The prevalence of *Linguatula serrata* nymphs in goats slaughtered in Kerman slaughterhouse, Kerman, Iran. Vet Parasitol. 2010; 171: 176–178.
- 8. Nourollahi Fard SR, Kheirandish R, Norouzi Asl E, Fathi S. The prevalence of *Linguatula serrata* nymphs in mesenteric lymph nodes in cattle. Amer J Animal Veterin Sci. 2010; 5: 155-158.

- 9. Radfar MH, Fathi S, Asgarinezhad H, Norouzi Asl E. Prevalence of *Linguatula serrata* nymphs in one-humped camel (*Camelus dromedarius*) in Southeast of Iran. Sci Parasitol. 2010; 11: 199-202.
- Haddadzadeh H, Athari S, Abedini R, Nia P, Nabian S, Haji-Mohamadi B. One-humped camel (*Camelus dromedaries*) infestation with *Linguatula serrata* in Tabriz, Iran. Iran J Arthropod-Born Dis. 2010; 4: 54-59.
- 11. Bamorovat M, Borhani Zarandi M, Mostafavi M, Kheirandish R, Sharifi I, Radfar MH. The prevalence of *Linguatula serrata* nymphs in mesenteric and mediastinal lymph nodes in one-humped camels (Camelus dromedarius) slaughtered in Rafsanjan slaughterhouse, Iran. J Parasit Dis. DOI 10.1007/s12639-013-0258-9.
- Shakerian A, Shekarforoush SS, Ghafari Rad H. Prevalence of *Linguatula serrata* nymphs in onehumped camel (Camelus dromedarius) in Najaf-Abad, Iran. Res Vet Sci. 2008; 84: 243-245
- 13. Rezaei F, Tavassoli M, Javdani Moosa. Prevalence and morphological characterizations of *Linguatula serrata* nymphs in camels in Isfahan province, Iran. Vet Res Forum. 2012; 3:61-65.

- Anaraki Mohammadi G, Mobedi I, Ariaiepour M, Pourmohammadi Z, Zare Bidaki M. A case report of Nasopharyngeal Linguatuliasis in Tehran, Iran and characterization of the isolated *Linguatula serrate*. Iranian J Parasitol. 2008; 3: 53-55.
- 15. Maleky F. A case report of *Linguatula serrata* in human throat from Tehran, central Iran. Ind J Med Sci. 2001; 55:439-441.
- Fata AM, Elahi R, Berenji F, Mirsalehi M. Pentastomiasis and report of the first case of halzoun syndrome in Khorasan province. Med J Mashhad Uni Med Sci. 1994; 37: 137-142 (In Persian).
- Sadjjadi SM, Ardehali SM, Shojaei A. A case report of *Linguatula serrata* in human pharynx from Shiraz, Southern Iran. Med J Islamic Rep Iran. 1998; 12: 193-194.
- 18. El-Hassan AM, Eltoum IA, El-Asha BMA. The Marrara syndrome: isolation of *Linguatula serrata* nymphs from a patient and the viscera of goats. Tran R Soc Trop Med Hyg. 1991; 85: 309.
- Lazo RF, Hidalgo E, Lazo JE, Bermeo A, Llaguno M, Murillo J, Teixeira VPA. Ocular Linguatuliasis in Ecuador: case report and morphometric study of the larva of *Linguatula serrata*. Am J Trop Med Hyg. 1999; 60: 405-409.

Available at: http://ijpa.tums.ac.ir